

NORMAL
CELL STRUCTURE

LOW
CELL DENSITY

POLYMEGETHISM
& PLEOMORPHISM

DYSTROPHIES
& TRAUMA

GUTTATA
AND FUCHS'

CORNEAL ENDOTHELIUM CELL STRUCTURE

KONANTM
SPECULAR
MICROSCOPY

NORMAL CELL STRUCTURE



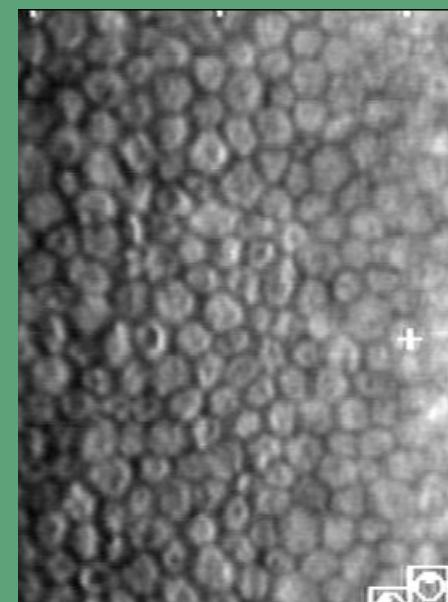

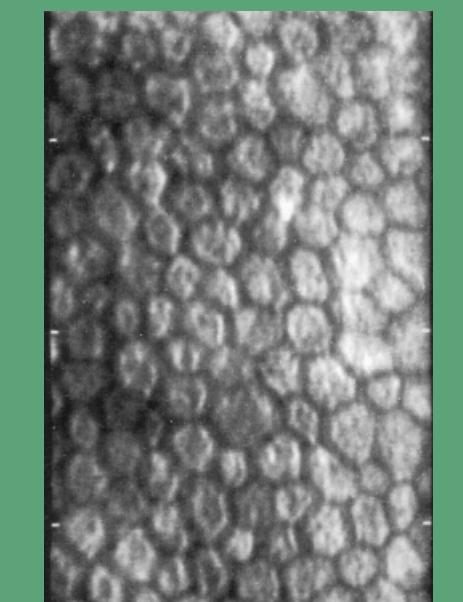

NORMAL
CELL STRUCTURE

LOW
CELL DENSITY

POLYMEGETHISM
& PLEOMORPHISM

DYSTROPHIES
& TRAUMA

GUTTATA
AND FUCHS'

KONAN™

NORMAL
CELL STRUCTURE

LOW
CELL DENSITY

POLYMEGETHISM
& PLEOMORPHISM

DYSTROPHIES
& TRAUMA

GUTTATA
AND FUCHS'

LOW CELL DENSITY



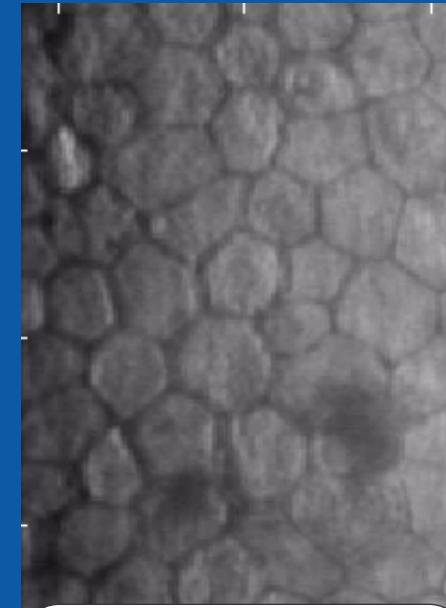

CD=623 Pach=553
very high surgical risk



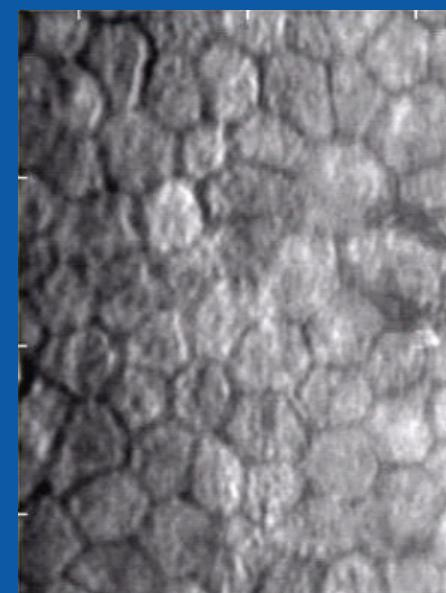

CD=832
very high surgical risk



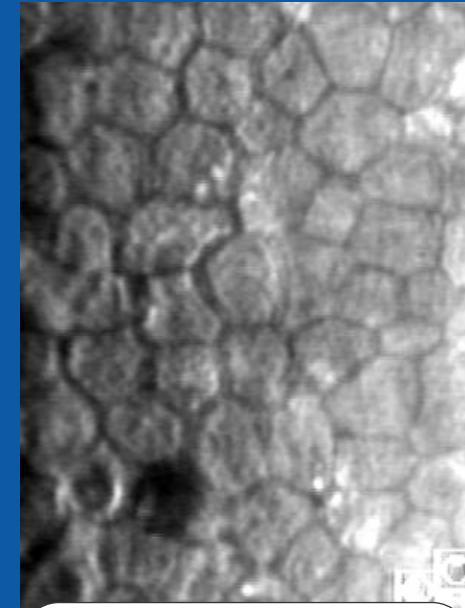

CD=789
very high surgical risk



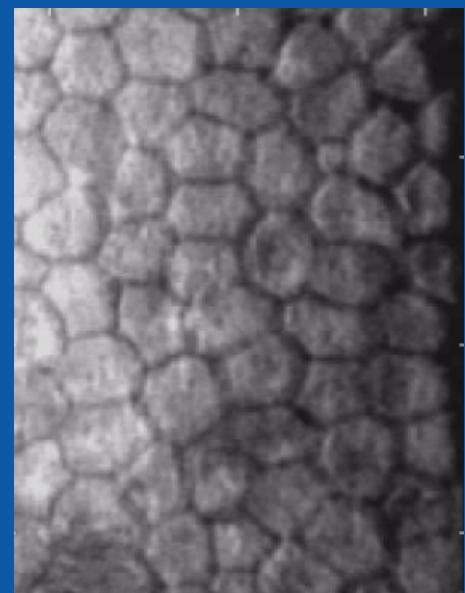

CD=883 Pach=531
very high surgical risk

NORMAL
CELL STRUCTURE

LOW
CELL DENSITY

POLYMEGETHISM
& PLEOMORPHISM

DYSTROPHIES
& TRAUMA

GUTTATA
AND FUCHS'

POLYMEGETHISM & PLEOMORPHISM

KONAN™



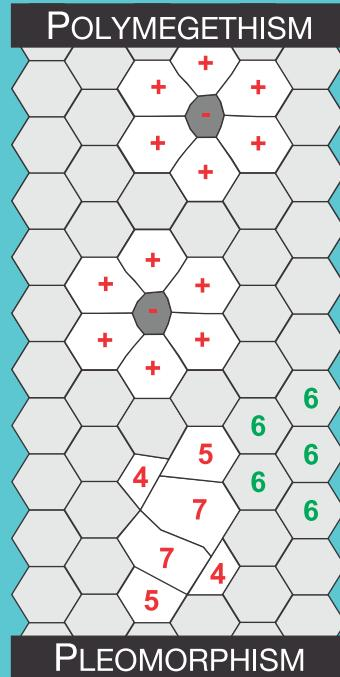

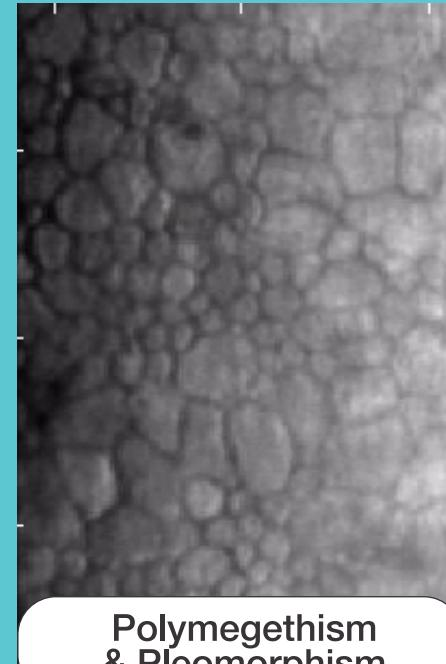

Polymegethism
& Pleomorphism



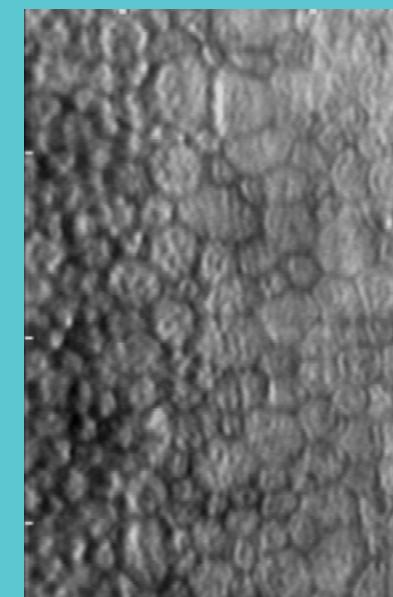

Extended wear contact
lens problems

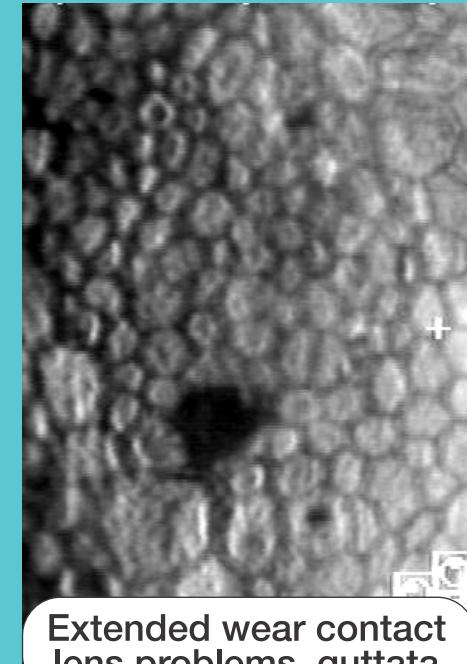

Extended wear contact
lens problems, guttata



Topical pharmaceutical
induced endotheliopathy

DYSTROPHIES & TRAUMA



Guttata obscured
endothelial cells

NORMAL
CELL STRUCTURE

LOW
CELL DENSITY

POLYMEGETHISM
& PLEOMORPHISM

DYSTROPHIES
& TRAUMA

GUTTATA
AND FUCHS'

KONAN™



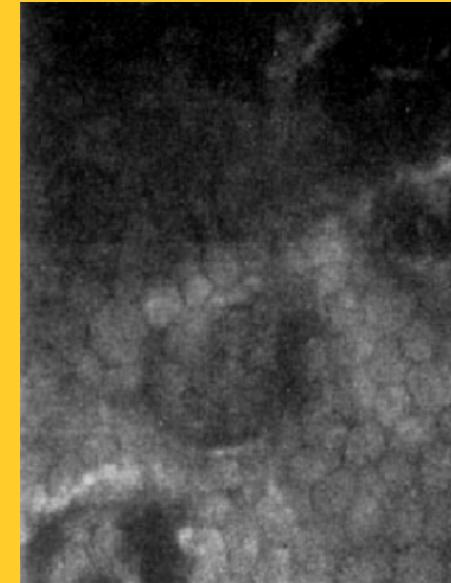

Vesicular posterior
polymorphous dystrophy



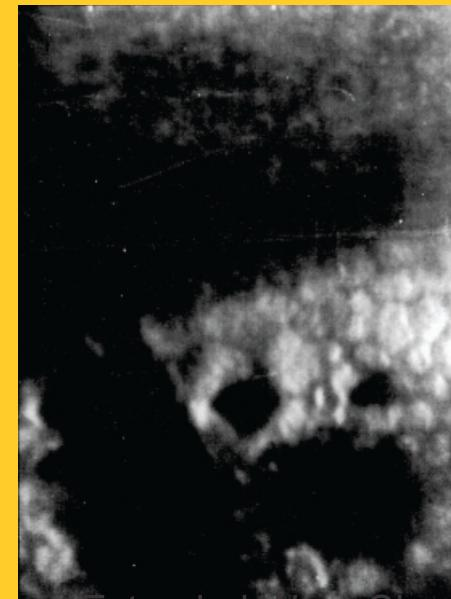

Corneal
trauma



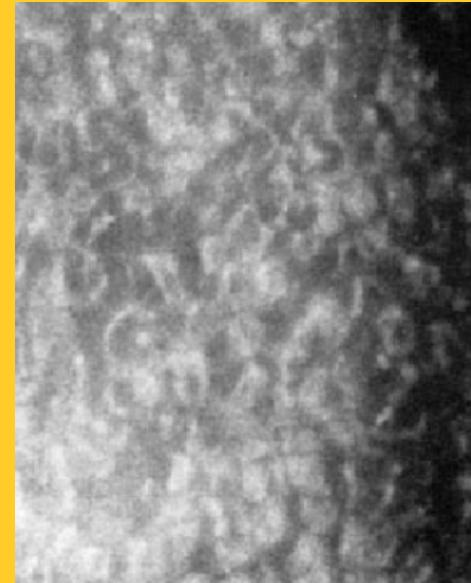

"I.C.E." Iridocorneal
endothelial syndrome

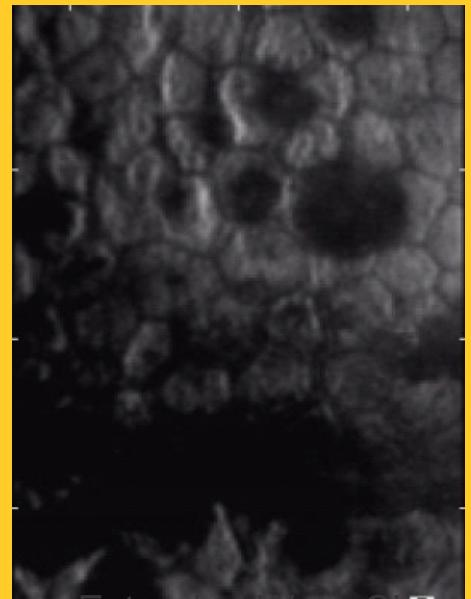

Post cataract
surgery

GUTTATA AND FUCHS'

KONAN™

Copyright 2010 Konan Medical USA, Inc. All rights reserved. www.Konan-USA.com



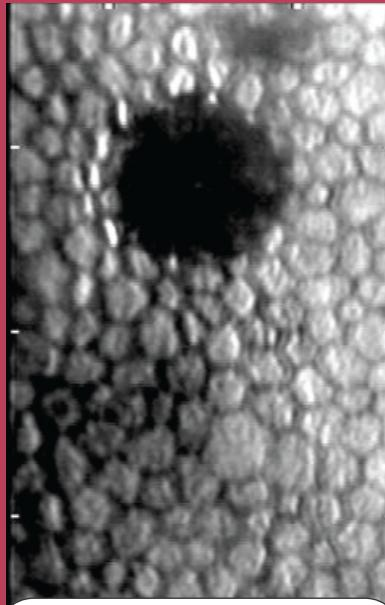

Guttata with
normal cell density



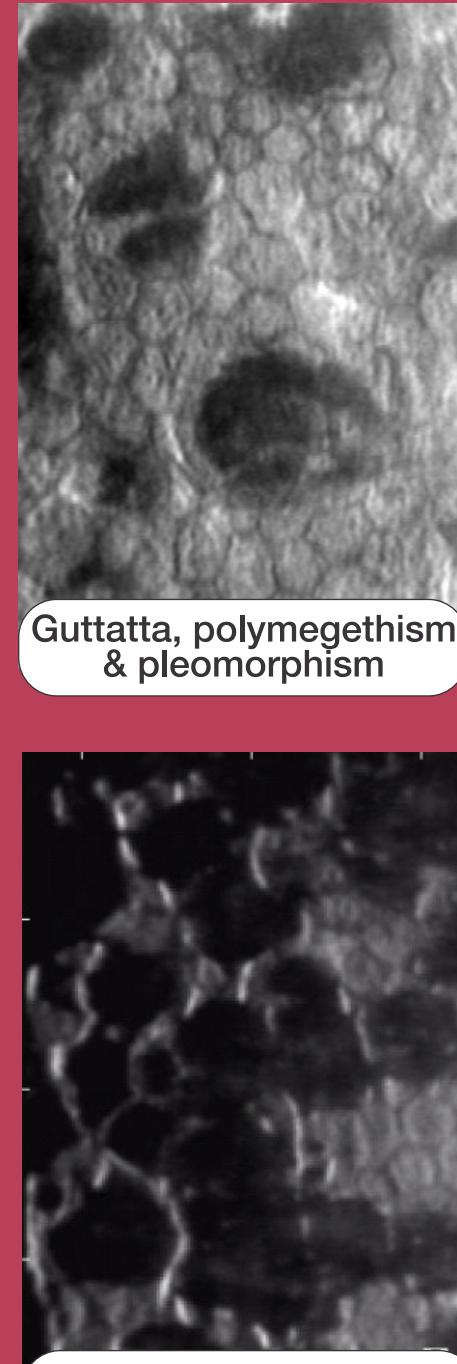

Guttata, polymegathism
& pleomorphism



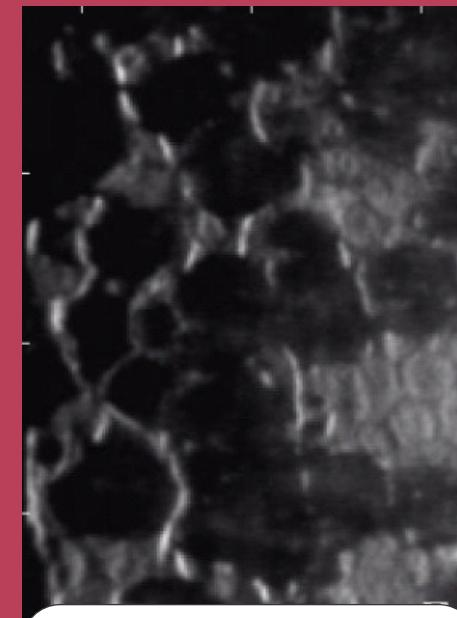

Guttata
(advanced)



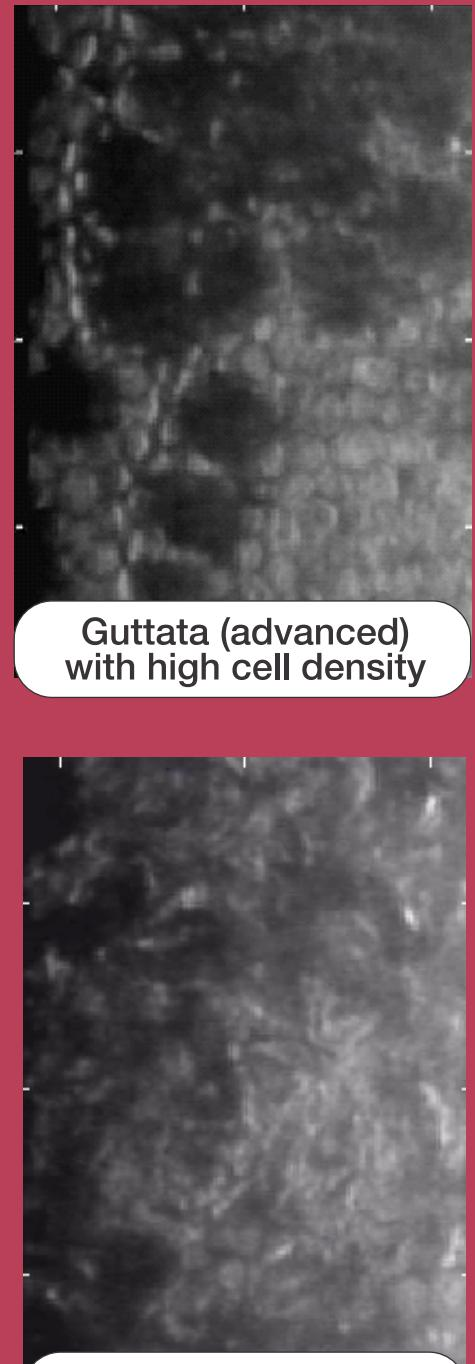

Fuchs'
dystrophy